



Managing Editor, Gilles Lefebvre Scientific Editor, Vinnie Della Speranza, MS, HTL(ASCP) HT, MT

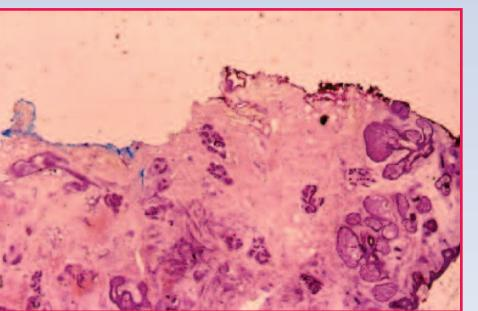

Fig. 1. 1999 H&E section pretreated for 15 minutes with 0.5% sodium hypochlorite immersion. 40X

Sodium Hypochlorite Soak for Freshly Excised Skin Tissue Prior to Grossing and Frozen Sectioning

Mechanism of Action as an Antiviral and Antimicrobial Agent and its Effect on Tissue Components and Staining

Marie Tudisco, HT(ASCP) Barbara Strippoli, HT(ASCP) Memorial Sloan Kettering Cancer Center New York, NY tudiscom@mskcc.org

Abstract

Histology and Mohs surgery laboratories frequently work with fresh unfixed patient samples that may pose a significant infectious risk to laboratory personnel. While fixation of tissues is thought to render them noninfectious, some

IN THIS ISSUE

Sodium Hypochlorite Soak for Freshly Excised Skin Tissue Prior to Grossing and Frozen Sectioning......1

- Laser Microdissection for the Histology Technician......5
- Stained Slides vs Noninvasive Imaging: Strange Bedfellows in Bone Research?..10

Facts About Alcohol Dehydration of Tissue Samples......23

Mark Your Calendar for 2006......24

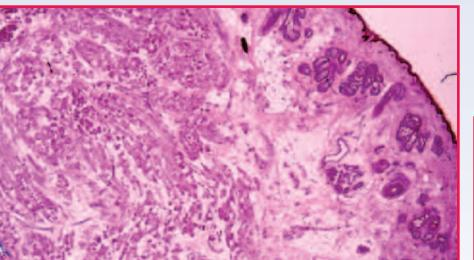

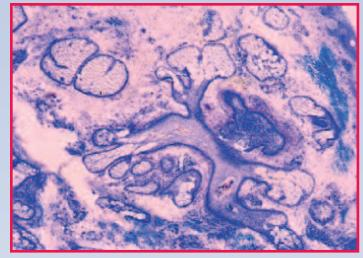

Fig. 3. 2000 Toluidine blue section pretreated for 15 minutes with 0.5% sodium hypochlorite immersion. 100X

laboratory techniques require that the samples remain unfixed for testing. While laboratory personnel understand the risks associated with working with fresh unfixed samples, there is still heightened anxiety that can be a source of distraction, possibly leading to an accidental exposure. We report a technique for adopting the prophylactic use of a 1:10 aqueous dilution of household bleach (5.25% sodium hypochlorite) as an antimicrobial and antiviral agent prior to the preparation of frozen sections, to reduce or eliminate risk to laboratory personnel. We also demonstrate the effects of sodium hypochlorite on fresh tissue for frozen sectioning from randomly selected stained slides collected over a 6-year period.

Introduction

In 1984, the CDC and NIH jointly published a set of guidelines for the safe handling of blood-borne pathogens.¹ Hepatitis B (HBV), hepatitis C (HCV), and human immunodeficiency virus (HIV) are among some of the transmissible agents that have been identified as posing a risk to laboratory personnel. While the CDC discourages the preparation of frozen sections on fresh frozen tissues from HIV patients, it recognizes that this testing may be necessary in some circumstances and has established decontamination guidelines for both the cryostat and laboratory countertops.² The virus can be introduced into any break in a staff member's skin during trimming of tissue for histological processing. To prevent infection in laboratory workers, standard precautions promulgated by CDC and OSHA must be observed when working with fresh tissue samples.

Sodium hypochlorite is an important reagent used in many disciplines including being universally employed as a decontaminant for work surfaces; an antimicrobial and antiviral agent in dentistry, veterinary medicine, and wound management; and as a fixative in human pathology, including tissue procurement; and marine and plant biology. Its mechanism of action will be explored.

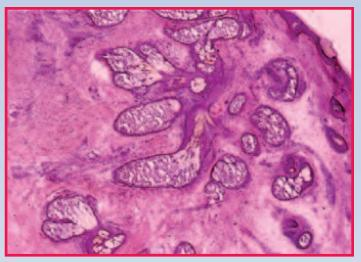

Fig. 4. 2001 H&E section pretreated for 15 minutes with 0.5% sodium hypochlorite immersion. 100X

Although little or no data are available on the prophylactic use of sodium hypochlorite as an antiviral or antimicrobial agent for fresh tissue prior to frozen sectioning and its effects on processing and staining, we believe reasonable conclusions can be made from data relating to its mechanism of action.

Sodium hypochlorite can be used in the following scenarios.

- a) As a decontaminant of transmissible diseases such as HIV, sodium hypochlorite can be used on work surfaces and instruments. Instruments are decontaminated in 15 minutes; work surfaces require 30 minutes of contact with the solution.³
- b) Sodium hypochlorite is the most widely used irrigating solution in endodontics. It is both an antimicrobial and tissue dissolving agent used in root canal procedures to dissolve pulp. Bovine pulp dissolves in 5.25% sodium hypochlorite, or household bleach, in as little as 20 minutes and up to 2 hours.⁴
- c) Human brains infected with Creutzfeldt-Jakob disease (CJD) are immersed in formic acid and sodium hypochlorite solutions greater than 2%. Two to three days may be needed to deactivate prions that occupy the entire brain surface. Sodium hypochlorite can eliminate prions on work surfaces if left undisturbed for 15 minutes.⁵
- d) In marine biology tests, sea cucumbers were dissolved in a test tube filled with sodium hypochlorite during a 24-hour immersion.⁶
- e) Tobacco seeds, treated with 0.5% sodium hypochlorite are sterilized in 5 minutes.⁷
- f) Dakin's solution (another name for 0.5% hypochlorite with a boric acid buffer) has long been used to kill germs and prevent germ growth in wounds. It is still used but is no longer recommended because it is cytotoxic and inhibits granulation.

Similarly, we have adopted a common practice of wetting or soaking fresh, known infectious specimens Randomly selected slides from 1999 to 2005, prepared for frozen sectioning in a 1:10 aqueous dilution of from excised human skin that had been soaked in a household bleach for a short duration prior to grossing solution of 0.5% sodium hypochlorite for 5 to and cutting. All other specimens are soaked for 15 minutes prior to frozen section processing, were 5 minutes. The known infectious samples, such as reexamined. There appeared to be comparable clarity of stain over a 6-year period for slides having been hepatitis B and C, HIV, Kaposi's sarcoma, and genital herpes and warts, are soaked for 15 minutes. When pretreated with 0.5% sodium hypochlorite. Tissue observed microscopically, no adverse effects on tissue components were easily identified and H&E and components, frozen preparation, or staining were noted. toluidine blue stains retained their original hues (Figs. 1-8).

Materials and Methods

Standard methods of fixing small tissues (5 mm to 1 cm) facilitate penetration. We know that matrix hardening fixation for paraffin blocks requires 1 hour per millimeter of tissue thickness. Traditionally, frozen sections cut on a freezing microtome are fixed in 10% formalin for only 1 to 2 minutes before sectioning.⁸ The volume of fixative should be 20 times the volume of tissue.⁹

Surgically excised Mohs tissue is received in the lab. Since the tissue can begin to float in the pan when immersed, the superior 12 o'clock surface is first marked with gentian violet to preserve orientation.

Known or suspected infectious tissue is immersed in a pan containing freshly prepared 0.5% sodium hypochlorite (one part household bleach to nine parts distilled water); it is placed under a fume hood for 15 minutes. All other specimens that come into the lab are routinely flooded with the solution for 5 minutes using a squeeze bottle. Tissue is then blotted dry, dyed, grossed, and processed by frozen section method, retrieved onto coated slides, and stained. Standard precautions are observed during processing.

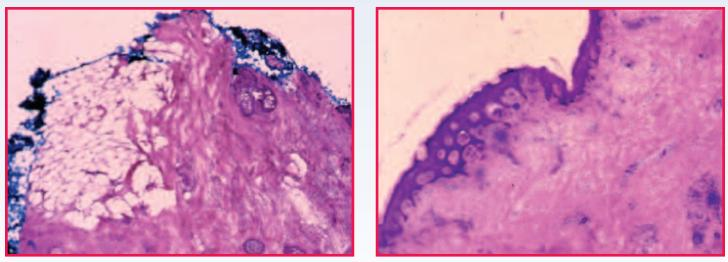

Fig. 5. 2002 H&E section pretreated for 15 minutes with 0.5% sodium hypochlorite immersion. 40X

Results

Advantages

- 1. 5.25% sodium hypochlorite (household bleach) is inexpensive and readily available (it also comes in a fresh scent).
- 2. Sodium hypochlorite suppresses, destroys, and prevents transmission of infectious agents.
- 3. At low concentrations, for short-term exposure, sodium hypochlorite is biologically compatible with frozen section microtomy.
- 4. Its suggested use as a prophylactic against infectious organisms in the laboratory may lessen fear of injury during the handling and preparation of fresh tissues.

Disadvantages

- 1. Sodium hypochlorite is highly corrosive and breaks down rapidly when diluted. A 1:10 dilution must be made fresh daily.
- 2. Sodium hypochlorite can be harmful if used by those with a hypersensitivity to chlorine bleach.
- 3. Tissue will dissolve completely in the solution if left for long periods.

Fig. 6. 2003 H&E section pretreated for 15 minutes with 0.5% sodium hypochlorite immersion. 40X

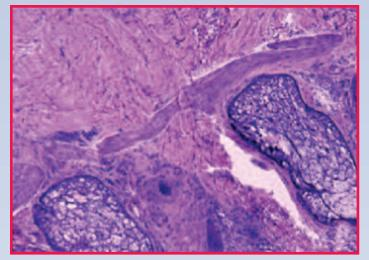

Fig. 7. 2004 H&E section pretreated for 15 minutes with 0.5% sodium hypochlorite immersion. 100X

4. Exact "fixation" time and solution concentration needed to completely destroy infectious agents in fresh tissue excised during the Mohs frozen section method are not known and must be determined empirically.

Discussion

Discussions about the biological effects of fixatives began as early as 400 B.C. with Hippocrates. A systematic study of fixatives began only after the invention of the microscope in the late 19th century. Generally, routine fixatives preserve cells, harden the matrix, and inactivate transmissible diseases. Although 0.5% sodium hypochlorite is not a standard tissue fixative, in some cases it is noted as a special oxidizing fixative when combined with formaldehyde.⁵

In addition, it has been reported that full-strength Clorox[®]* Bleach added as an oxidant in the preparation of Harris hematoxylin intensifies the stain while effecting bacterial stasis of the solution.¹⁰

High concentrations of sodium hypochlorite rapidly destroy and dissolve organic tissue. It is highly corrosive and has a short shelf life when diluted. Other fixatives such as 95% ethanol will inactivate the AIDS virus but should be avoided, since they inhibit the freezing point of tissue. Transmissible organisms are inactivated by 10% formalin, but it leaves a black precipitate in the stained sections. Unfixed proteins are sticky and aid in bonding tissue to a slide. Formalin fixation inhibits bonding. Sodium hypochlorite (NaOCl) acts as a solvent on organic tissue. Chlorine presents antimicrobial and antiviral action by inhibiting bacterial enzymes. This can be attributed to the high pH (12), which causes chemical injuries and degradation to organic compounds.

The amino acid reaction of chloramines interferes with cellular metabolism. Oxidation speeds up irreversible bacterial enzyme inhibition.

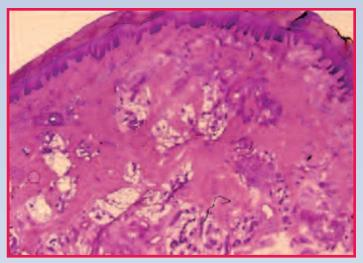

Fig. 8. 2005 H&E section pretreated for 5 minutes with 0.5% sodium hypochlorite wet flush. 40X

Saponification verifies that exposure to sodium hypochlorite can cause dissolution of organic tissue. If you were to get concentrated bleach on your skin, you would feel the results of a chemical reactiona slippery texture coming from the bleach that is degrading fatty acids in the skin-causing the formation of soap and glycerin, if the reaction continues long enough. The dissolution of tissue is directly proportional to the concentration of sodium hypochlorite and duration of exposure.

When bleach is added to water, it forms sodium hydroxide (NaOH) and hypochlorous acid (HOCl).¹¹ This less alkaline reaction increases microbicide activity with less tissue degradation.

In one Brazilian study, exposure tests were conducted to determine the minimum antimicrobial inhibitory effects of concentrations of solutions ranging from 0.5% to 5% with direct exposure at 5, 10, 15, 20, and 30 minutes. Organisms tested were: Staphylococcus aureus, Escherichia faecalis, Pseudomonas aeruginosa, Bacillus subtilis, and Candida albicans. The minimum concentration of sodium hypochlorite required to inactivate all microorganisms was 0.5% at all time periods.⁴

In another Brazilian study, 0.5% sodium hypochlorite foot baths were found to be effective as an antisepsis for preventing pedal infection in cattle. In addition, the treated cattle suffered no interdigital irritation or local vascular congestion from the treatment while cattle treated for an average of 20 minutes with a 1% solution did present irritation at all time intervals.¹²

Conclusion

Sodium hypochlorite rapidly dissolves tissue and destroys transmissible microorganisms. Its effectiveness as a germicidal decontaminant on porous work surfaces is documented. We have no reservations adopting it as a soaking agent for Mohs fresh tissue prior to grossing and frozen sectioning, since tissue will be discarded after microscopic evaluation.

Generally, our samples are 3 mm thick. Based on the mechanism of action in regard to tissue dissolution capacity, we believe the minimal required concentration of sodium hypochlorite for use as an antimicrobial and antiviral agent can be effective in helping prevent the spread of infectious disease in the event of injury to laboratory personnel during processing of frozen sections. Short-term fixation in 0.5% sodium hypochlorite is biologically compatible with the process and presents low toxicity to host cells. The integrity of the stain is preserved and remains no fading. We find that by lowering the pH through dilution (1:10), the working solution becomes less alkaline, resulting in a vivid, long-lasting stain while preserving the integrity of the tissue.¹³

The practice of isolating and analyzing a single cell or vivid after 5 years. The result is a permanent slide with cell type from stained tissue on a slide has come into mainstream use through the technology known as laser microdissection (LM), which provides molecular information about DNA, RNA, and proteins in targeted tissue samples.¹⁻⁴ Histology technicians (HTs) have been incorporated into the LM process because Based upon these observations, we believe that as a of their expertise in tissue handling.⁵ This technique fixative for frozen sectioning, sodium hypochlorite offers numerous opportunities for the optimization of offers optimal penetration of small tissues through handling samples. In the LM laboratory of the National immersion at 5 to 15 minutes in a low but adequate Institute of Environmental Health Sciences (NIEHS), 0.5% dilution with water (1:10). Under these we have optimized a methodology based upon conditions, its biological compatibility presents low experience and needs of researchers. Frozen sections toxicity to host cells. are briefly stained to identify and then remove targeted cells, which are digested in buffer. The cellular In our experience of using sodium hypochlorite to material is then enriched and analyzed for molecular wash fresh skin samples, we find no deleterious effect on staining or significant alteration of microscopic information. Because morphological preservation of tissue can be greatly compromised during processing appearance in these tissues, which suggests that the due to the speed at which the samples must be handled proposed sodium hypochlorite wash offers a viable to protect the molecular targets of interest, we have strategy for reducing infectivity in fresh tissues. optimized this part of the protocol. The NIEHS Acknowledgments guidelines were configured to facilitate optimal We would like to thank our Mohs surgeon, Kishwer S. specimen handling for pathologists and molecular Nehal, MD. We would also like to thank Adriana Ward, biologists, in order to achieve the correct diagnosis.⁶

HT(ASCP) and Yogesh G. Patel, MS.

*Clorox is a registered trademark of The Clorox Company.

References

1. Agent summary statement for human immunodeficiency viruses (HIVs) including HTLV-III, LAV, HIV-1, and HIV-2. Source: MMWR 37(S-4) [Harvard Web site]. April 1 1988. Available at: http://research.bwh.harvard.edu/hiv.htm. Accessed April 21, 2006. 2. Swisher BL, Ewing EP. Frozen section technique for tissues infected by the AIDS virus. J Histotechnol. 1986:9:29.

3. ABC of safe practices [Hoslink Web site]. 2001. Available at: http://www.hoslink.com/Ellis/AIDS.htm. Accessed April 21, 2006.

4. Estrela C, Estrela CR, Barbin EL, Spano JC, Marchesan MA, Pecora JD. Mechanism of action of sodium hypochlorite. Braz Dent J [serial online]. 2002;13:113-117. Available at: www.forp.usp.br/brazilian.php. Accessed April 21, 2006.
 5. Aravich PF, Phelps C, Guido W. The do's and don'ts of taking human brain tissue into

the classroom. SFN Committee on Neuroscience Literacy. 2000;26:38. Available at: http://faculty.washington.edu/chudler/cnldo.html. Accessed April 21, 2006.

6. Howey RL. Permanent slides: pros and cons. Micscape Magazine [serial online]. March 1999. Available at: http://www.microscopy-UK.org.UK/mag/indexmag.html. Accessed April 21, 2006.

7. Nishimura A, Tamaoki M, Sakamoto T, Matsuoka M. Over-expression of tobacco knotted 1-type class1 homeobox genes alters various leaf morphology [in Japanese]. *Plant Cell Physiol*. 2000;41:583-590.

8. Debiden D. A new oxidant for Harris' hematoxylin. *HistoLogic*. 1991;21(2):18.

9. Ritenur M, Crisosto C. Hydrocooler water sanitation in the San Joaquin Valley stone fruit industry. Central Valley Postharvest Newsletter. April 1996. 10. da Silva LAF, Coelho KO, de Mesquita AJ, Couto DV, Souza MCS, Atayde IB. The effects of sodium hypochlorite on mesophilic aerobic bacteria of the interdigital space of healthy cattle. [Israel Veterinary Medical Association Web site.] 2002. Available at: http://www.isrvma.org/articles/57_3_2.htm. Accessed April 21, 2006. **11.** Auletta M, Strippoli B. How the pH of Loid Mesthsia Effects H&E Staining for Mohs

Surgery. Poster presented at: the American College of Mohs Micrographic Surgery and Cutaneous Oncology meeting; 1995.
12. Donovan M, Present H. Cryotechniques for light microscopy. Woods and Ellis. 2000. Available at: http://home.primus.com.au/royellis.fr.htm. Accessed April 21, 2006.

13. Srinivasan M, Sedmak D, Jewell S. Effect of fixatives and tissue processing on the content and integrity of nucleic acids. Am J Pathol. 2002;161:1961-1971

Laser Microdissection for the Histology Technician

Pat Stockton, HT Laboratory of Experimental Pathology **National Institute of Environmental Health Sciences Research Triangle Park, NC** stockton@niehs.nih.gov

Protocols for LM

Protocols for LM originated from guidelines for enzymological techniques.⁷ A comprehensive reference book has been published about LM, detailing molecular protocols and applications.7 Alcohol-based fixatives increase nucleic acid yield. Digestive enzymes (or

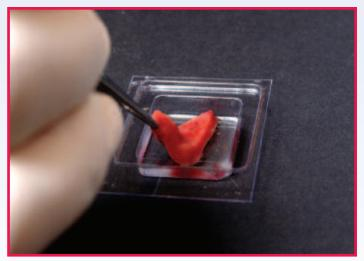

Fig. 1. In a sterile disposable cryomold, rodent liver is oriented in a small amount of Tissue-Tek® OCT.

proteases), including DNase and RNase, loosen linked cellular components. Two enzymatic manipulations include stoppage of all enzymatic activity prior to LM, and digestion of the target sample after LM. Total desiccation of the tissue section, which temporarily turns off enzymatic degradation, constitutes an ephemeral action that is most hazardous for RNA; for this reason, a maximum microdissection time of 20 minutes is recommended. While in a desiccated state, DNA is stable for much longer times.

Base solutions for all LM staining protocols start with nuclease-free water, absolute ethanol, and xylene. Fixation and dehydration steps are completed in seconds, not minutes. Because organic stains may inhibit the molecular yield, optimization is essential. Publications have documented the adverse effect that routine hematoxylin can have on molecular analysis.^{8,9} Tissue sections for LM are not coverslipped, however, one of the serial sections can be used as a map slide by staining with routine hematoxylin and eosin (H&E) and then coverslipping, to allow for improved cellular identification. With these points in mind, one can see the need for preliminary testing and optimization of the protocol for each LM project.

The NIEHS LM lab starts every project by outlining expectations with the primary investigator. If the study utilizes patient samples, all Internal Review Board (IRB) consents must be in place. A clinical pathologist works closely with the primary investigator and HT to make a diagnosis, providing documentation for each sample. The HT should be prepared to discuss optimized tissue handling approaches with the surgical staff or necropsy technician. By beginning with proper sample handling procedures in the surgical suite, the process will be off to a good start.

Optimal Collection of Tissues

At NIEHS, we have a procedure that yields the best quality and greatest quantity of RNA for amplification and microarray analysis of human and rodent samples. It requires that the target sample must be handled under RNase-free conditions in a near-sterile environment. This is achieved by prepping the tissue collection area with an RNase-destroying solution (available from many manufacturers), rinsing the area well with nuclease-free water, and allowing it to dry. Sterile disposable weigh boats and sterile gauze, blades, and gloves that are changed often are a necessity. Time is critical when dealing with enzymatic activity. We have found that tissue collected and placed in Tissue-Tek[®] OCT[™] (optimal cutting temperature) (Sakura, Torrance, CA) solution within 5 minutes is optimal. Disposable Tissue-Tek[®] Cryomolds[®] (Sakura, Torrance, CA) are used to circumvent any cross-contamination that may result from reusable cryomolds. The Tissue-Tek® Cryomold, with the specimen oriented in OCT, is placed on a metal disc that is precooled before use and then embedded in dry ice. This method helps with tissue orientation and enhances freezing in a quick and even manner before storage in the -80°C ultrafreezer.



Fig. 2. Liver sample is immediately transferred onto a precooled metal disc in dry ice for rapid freezing. Proceed to cryostat sectioning for LM or transfer labeled sample to -80°C ultrafreezer for storage.



Fig. 3. Cryostat sections are placed immediately into a slide box precooled in dry ice.

In a sterile disposable cryomold, orient tissue section with a small amount of Tissue-Tek[®] OCT (Fig. 1).

Immediately transfer cryomold with oriented sample onto a precooled metal disc for rapid freezing (Fig. 2). Proceed to cut frozen sections for LM or transfer sample to the -80°C ultrafreezer for storage.

To minimize and prevent desiccation at -80°C, place the labeled cryomold with tissue into a small sealed plastic bag also labeled with the sample identification. Samples for LM should not be removed from the freezer multiple times for sectioning; we have found that two removals are the maximum number before RNA integrity is compromised.

Knowing how fixation affects the molecular components in tissue is helpful in determining tissue handling procedures.¹⁰ Enhancement of molecular kits and their protocols have enabled researchers to isolate RNA from 10% neutral buffered formalin-fixed paraffin-embedded LM samples for quantitative polymerase chain reaction (PCR).

Cutting Sections high sensitivity (HS) cap system to overcome Presently, cryostat sections are used most often in our nonspecific transfer; however, capture area is reduced lab. Thicker sections often prove to be less reliable in by half, and problems with pickup may occur. obtaining optimal LM results. A good guideline for For diagnosis, the first section is mounted on a fresh choosing the proper section thickness is to find the charged slide, stained with H&E, and coverslipped. The thickness that allows retention of a distinct outline of a next 5 serial sections are placed on the appropriate single cell among the population of assorted cells. The slide type (Table 1) and stored immediately in a slide NIEHS baseline LM protocol directs the user to cut box partially buried in dry ice (Fig. 3). 8-micron sections with no more than 2 sections per slide. Mounting more than 2 sections per slide will allow Cutting continues in this manner: slide #6 is placed on a charged slide for H&E with coverslipping, and serial sections #7-10 are held on dry ice for LM. Once cryostat sectioning is complete, the sample is removed

previous sections to thaw partially, thus compromising RNA integrity. Less stringent tissue handling may suffice for quantitative reverse transcriptase (QRT) PCR analysis but will not prove optimal for microarray. from the cryostat and immediately placed with the slides at -80°C for storage. These slides should be used **Different Slides for Different Instruments** for LM within 1 week of sectioning. This is typical of The type of slide used is directly related to the laser the approach we use to begin an LM project; however, platform. Table 1 explains the slide types used with the needs of the investigator may warrant protocol instrumentation available at the NIEHS lab. modification, altering the number of slides to be made.

For the Leica AS Laser Microdissection (LMD) **Preparing for the LM session** instrument (Leica Microsystems, Inc, Bannockburn, IL), Fresh lysis buffer is made the morning of the scheduled LM session. Many kits are offered that include the appropriate buffer (Table 2). The expiration date should be checked and the buffer vortexed briefly before using. The slides to be stained are removed and held buried in dry ice. To obtain an RNase-free stain setup, dishes must have been cleaned with the aforementioned commercial solution, rinsed well in nuclease-free water, and air dried. For small sets of slides, sterile plastic 50-mL conical tubes can be used for one or two slides, stained back to back; 35 mL of solution is sufficient to cover the slides. Solutions need to be changed after staining 4 slides or 2 slide batches (back to back). The tubes are discarded after 1 day's use. All dilute solutions are made with nuclease-free water. Stains are made fresh and filtered. For DNA work, we use fresh Mayer's hematoxylin solution (Sigma, Atlanta, GA) filtered between tissue/project sets, and changed each day. The standard LM staining protocol follows basic histologic principles but is carried out much faster than routine histological protocols. If left in xylene for more than 5 minutes, PEN foil slides may separate. With these limitations in

the polyethylene naphthalate (PEN) foil is the type of slide we use most often. The glass behind the foil membrane maintains a rigid support for the placement of frozen sections. With an immunofluorescence (IF) protocol, autofluorescence may occur with PEN foil slides. Polyethylene terephthalate (PET) or polyethylene (POL) foil membrane is the better choice. POL foil is thinner but will not withstand acetone fixation. PEN. PET, and POL foil slides are available from laser microscope manufacturers. For the Arcturus PixCell IIe Laser Capture Microdissection (LCM) instrument (Arcturus, Mountain View, CA), the new cytogenetic slide (Erie Scientific Company, Portsmouth, NH) has recently performed well. In the past, regular uncharged slides allowed for nonspecific transfer at ambient points of nonmelting, especially problematic for tiny biopsies. To achieve minor charge but still melt and lift by focally activating the EVA with the laser, we remove the packaging from charged slide boxes, date the box, and allow the charge to dissipate for 2 to 3 weeks. This procedure has proven effective, permitting only the cells of interest to be transferred. Arcturus offers the mind, we follow the LM protocol on the next page.

nstrument	Laser type	Slide platform	Slide platform	Slide platform
Leica AS/LMD	UV* laser ¹¹ /ablation 337 nm laser	PEN foil membrane mounted on frosted slide ¹²	PET foil membrane on metal frame ¹² • better fluorescence	 POL foil membrane on metal frame¹² best for IF warning: acetone will dissolve POL foil
Arcturus PixCell IIe LCM	IR [†] laser/EVA ^{‡2} spot melting 810 nm laser	New frosted-end and noncharged slides	Dissipated charge from opened charged slides	New Erie Superfrost Excell™ slide (performed well with brain sections)

^{*} Ultraviolet

[†] Infrared. [‡] Ethylene vinyl acetate.

LM Protocol

- 1. Fix frozen section in 70% ethanol for 1 minute.
- 2. Rehydrate in nuclease-free water for 15 seconds.
- 3. Apply fresh filtered stain for 30 seconds to 1 minute.
- 4. Use a bluing agent (if using Mayer's hematoxylin), such as 1X automation buffer or 0.5% lithium carbonate made fresh in nuclease-free water, for 30 seconds.
- 5. Rinse in nuclease-free water for 30 seconds.
- 6. Begin dehydration, with fresh 95% ethanol made with nuclease-free water, for 30 seconds.
- 7. Continue dehydration with fresh high-quality absolute ethanol for 30 seconds.
- 8. Complete dehydration using fresh high-quality absolute ethanol for 30 seconds.
- 9. Clear using fresh high-grade xylene for 1 to 5 minutes.
- 10. Air-dry under laboratory hood for complete desiccation, 2 to 5 minutes.

The drying step is optimal for every protocol but most critical for the Arcturus cap system. Any tissue moisture will hinder the cap material (EVA) from attaching to the desired cells, resulting in unsuccessful removal. Enzymes require water, which degrades tissue components. Complete desiccation allows the maximum amount of handling time.

Our observations have shown that both RNA yields and RNA integrity are diminished by Mayer's hematoxylin. After testing several stains, we found that cresyl violet acetate (Sigma, Atlanta, GA) yields the best morphology and good-quality RNA for downstream microarray analysis. This 0.1% stain solution is made fresh and filtered using a 10-cc syringe fitted with a 0.22-micron filter unit. This protocol gives superior nuclear detail in 8-micron frozen sections of rodent brain and liver. While waiting for desiccation, the HT can prepare the LM instrument, pipettor, barrier tips, and appropriate lysis buffer solution. Sterile 500-mL microcentrifuge tubes are used for sample collection in most studies. The details of instrument preparation can be found at the Web sites of the individual instrument suppliers.^{13,14}

LM Harvesting of Cells and Image Acquisition

After LM, digestion of the harvested material by enzymatic action is performed. Table 2 provides a general guideline of buffer types used in our lab for the specific applications. Each molecular method requires a different lysing buffer. However, research may soon make it possible to have one buffer that can be used in all of the molecular methods.

Once the sample is in the proper lysing buffer, it is heated in order to activate the enzyme. The cellular components are now available for isolation and molecular analysis. Different molecular assays require different amounts of microdissected material. The molecular biologist must think in terms of picograms and nanograms for analysis and acquisition of data. Analysis for loss of heterozygosity, with DNA material, can be completed with as few as 1000 microdissected cells by PCR.¹⁵ QRT-PCR can be run with 500 microdissected cells initially handled for RNA,¹⁶ and a Western blot analysis can be validated from an area of microdissected tissue as small as 10⁶ microns squared.

Almost all LCM publications describe the microdissection target in terms of number of cells. Often the cell count data actually represent cell fragments. A frozen section cut at 8-10 microns may not contain whole cells. The total number is an approximation at best (see Table 3).

The final element to consider is image acquisition. LM instruments offer imaging software to enhance accurately the molecular data. Most publications show the map (H&E, coverslipped) slide with a designated

Table 2. — Types of Buffers for Specific Analysis		
Microdissected material to be analyzed	Lysing buffer	
DNA	Proteinase K-containing buffer	
RNA	eta-mercaptoethanol-containing buffer	
Protein	IEF^{\star} for protein identification or SDS^{\dagger} buffer for Western blot analysis	

* Isoelectric focusing.

[†] Sodium dodecyl sulfate.

Table 3. — Microdissected Area Given by NIEHS Instruments			
Microdissected material to be analyzed	Lysing buffer		
Arcturus PixCell IIe (LCM)	Instrument gives approximate cell count. Tissue cut at 8-10 microns oftentimes is not a whole cell		
Leica AS/LMD	Instrument gives area in micron-square totals		

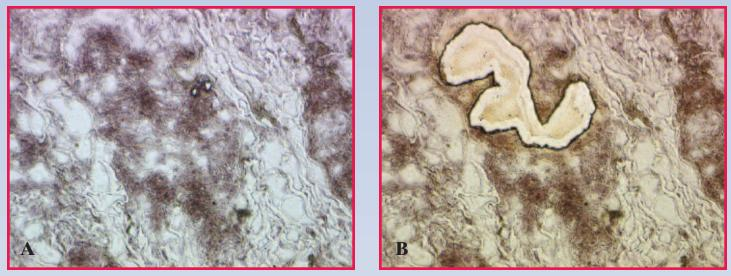

A. Before LM

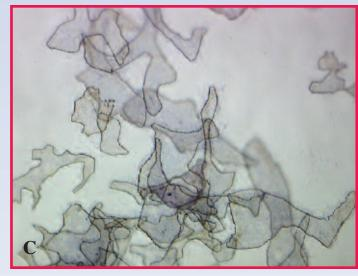

C. LM samples in lysing buffer

Fig. 4. Frozen human lung sample stained per LM protocol. A) Target area imaged before laser microdissection. B) Target area cut out by UV laser. C) All targeted areas have collected in microcentrifuge cap containing 50 microliters of DNA lysing buffer.

area marked for microdissection. The second imag depicts a serial section, briefly stained and uncovered with the matching area before and after LM. These images, together with the molecular data, validate the study. Uncoverslipped, briefly stained slides displat poor morphology but with practice and usage of landscaping techniques, the HT can mark the same are on all 3 images (map, before LM, and after LM) (Fig. 4 Both NIEHS instrument platforms allow images to be made of the microdissected sample removed from the tissue slide, which provides an informative presentation when coupled with the molecular data.

Optimizing each protocol step from collection throug staining will allow the LM user to harvest the higher quality molecular target for subsequent analysis.

References

1. Emmert-Buck MR, Bonner RF, Smith PD, et al. Laser capture microdissecti *Science*. 1996;274(5289):998-1001.

 Bonner RF, Emmert-Buck M, Cole K, et al. Laser capture microdissection: molecu analysis of tissue. *Science*. 1997;274(5342):1481-1483.

3. Simone NL, Bonner RF, Gillespie JW, et al. Laser-capture microdissection: oper

B. After UV LM

ge d, se	the microscopic frontier to molecular analysis. <i>Trends Genet</i> . 1998;14(7)272-276. 4. Bova GS, Eltoum IA, Kiernan JA, et al. Optimal molecular profiling of tissue and tissue components: defining the best processing and microdissection methods for biomedical applications. <i>Mol Biotechnol</i> . 2005;29(2):119-152.
ne	5. Fend F, Specht K, Kremer M, Quintanilla-Martinez L. Laser capture microdissection in pathology. <i>Methods Enzymol.</i> 2002;356:196-206.
ay of	6. National Institute of Environmental Health Sciences Laboratory of Experimental Pathology. Laser microdissection [NIEHS Web site]. Available at:
ea	 http://dir.niehs.nih.gov/dirlep/lcm/. Accessed April 24, 2006. 7. Conn MP, ed. <i>Methods in Enzymology</i>. San Diego, Calif: Academic Press; 2002. Laser Capture Microscopy; vol. 356.
ŀ).	8. Srinivasan M, Sedmak D, Jewell S. Effect of fixatives and tissue processing on the
be	content and integrity of nucleic acids. <i>Am J Pathol</i> . 2002;161:1961-1971. 9. Burton MP, Schneider BG, Brown R, Escamilla-Ponce N, Gulley ML. Comparison of
ne on	histologic stains for use in PCR analysis of microdissected, paraffin-embedded tissues. <i>Biotechniques</i> . 1998;24(2):86-92.
Л	10. Murase T, Inagaki H, Eimoto T. Influence of histochemical and immunohistochemical stains on polymerase chain reaction. <i>Mod Pathol.</i> 2000;13(2):147-151.
gh	11. Welch AJ, Motamedi M, Rastegar S, LeCarpentier GL, Jansen D. Laser thermal ablation. <i>Photochem Photobiol</i> . 1991;53(6):815-823.
st	12. Leica Microsystems. New Metal Frame POL Slides. <i>The Cutting Edge Newsletter</i> .
SL	 Winter 2004;6. 13. Arcturus. Available at: http://www.arctur.com. Accessed April 24, 2006. 14. Leica Microsystems. Available at: http://www.leica-microsystems.com/home/index1.html.
	Accessed April 24, 2006.
on.	15. Patel AC, Anna CH, Foley JF, et al. Hypermethylation of the p16 (Ink4a) promoter in B6C2F1 mouse primary lung adenocarcinomas and mouse lung cell lines.
ılar	<i>Carcinogenesis</i> . 2000;21(9):1691-1700. 16. Goldsworthy SM, Stockton PS, Trempus CS, Foley JF, Maronpot RR. Effects of fixation on RNA extraction and amplification from laser capture microdissected tissue.
ing	Mol Carcinog, 1999;25(2)86-91.

Stained Slides vs Noninvasive Imaging: Strange Bedfellows in Bone Research?

Robert A. Skinner, HTL (ASCP) Larry J. Suva, PhD, Director **Center for Orthopaedic Research University of Arkansas for Medical Sciences** Little Rock, AR

David M. Findlay, PhD **Professor of Orthopaedic Research Department of Orthopaedic and Trauma** The University of Adelaide Adelaide, Australia

skinnerroberta@uams.edu

Introduction

Most veteran histologists have heard the following at one time or another: "You will be replaced by a machine; Histology will be supplanted by imaging modalities." In the clinical arena circa 1980, it was the advent of the cell sorter. In the 1990s in the orthopaedic research field, it was various evolutions of x-ray and computed tomography (CT). In each venue, however, quality histologic preparations are paramount for accurate disease diagnosis and the identification of cellular mechanisms.

Bone research combines aspects from a number of disciplines. Histology lends variants of paraffin microtomy and staining for decalcified bone and connective tissue, and polymer or resin microtomy for undecalcified bone. Systems for cutting and grinding of resin-embedded bone containing metallic implants have been developed for the study of tissue growth into and around orthopaedic prosthetic devices. The discipline of radiology contributes film, and more recently, digital single-plane x-rays. Body composition and bone mass are now measured with dualenergy x-ray absorptiometry (DEXA). Standard CT analysis has morphed into peripheral quantitative computed tomography (pQCT) and micro computed tomography (micro CT), allowing for the threedimensional evaluation of bone in vivo or ex vivo. Positron emission tomography (PET) scan instruments are now being utilized in bone infection and metastasis studies. Micro MRI units are available in orthopaedic research core laboratories for imaging all aspects of the musculoskeletal system. More recently, in vivo imaging systems (IVIS) that image bioluminescence and fluorescence have become standard members of the orthopaedic research armada. In addition, biomechanics, the study of forces and strains on the development and structural integrity of bone, is still a prominent focus in orthopaedic research.

Bone is a complex tissue that undergoes remodeling throughout life in order to maintain skeletal integrity. As a result, bone can both adapt to altered loading and repair fractures. Defects in integrity may be expressed in terms of mineral density, cellular deficiency (either in numbers or function), or in combinations of these. It is this multiplicity of factors that makes bone research challenging. The biology of the osteoclast, or teams of osteoblasts, needs to be considered not only independently but also in relationship to one another, and relative to the physical load in an environment of specific biochemical and endocrine entities being produced by the body. The best studies will include many of the investigative modalities previously mentioned, employing the imaging devices as monitoring tools, and the histology for obtaining high resolution and mechanistic information. And in the end, the bottom line for all this remains: How can this information be used in the prevention of disease and improvement of quality of life for those already afflicted?

A number of important bone pathologies are characterized by loss of bone, either systemically, as in osteoporosis, or locally, as in periodontal bone loss, rheumatoid erosions of the joints, cancer-mediated bone destruction, and periprosthetic loosening. Conditions such as rheumatoid arthritis and osteoarthritis (OA) involve both bone and cartilage.¹ Intense research efforts have provided considerable insight into the mechanisms of bone turnover in health and disease, and have led to the identification of many of the molecules involved in these processes. However, it is clear that a more complete understanding of bone diseases, and the development of improved therapies, will require the coordinated use of all current experimental techniques.

Current Studies: Histology Is the Foundation

Basic science studies facilitate investigation into cell biology and sophisticated skeletal phenotyping, as well as conventional orthopaedic pursuits, including biomechanical evaluation of implant function.² Many of these in vivo studies utilize animal models, including osteomyelitis in rabbits³ and distraction osteogenesis in rats and mice.4,5 Combination studies with these platforms include antibiotic efficacy, drug therapies, therapeutic agent delivery, and implantation.⁶

Rats and mice provide an excellent platform for the study of basic bone growth, healing, and response to injury. The immunologic compatibility between human and murine specimens, combined with precision processing of bone samples, has fostered studies on the effects of growth factors, diet, and specific diseases on bone growth and healing. The noninvasive imaging-to-histology pathways in these studies have crossovers and evolutions that closely parallel human clinical diagnostic conduits.

After all, many of the basic studies are developed to answer questions spawned by events seen in the emergency room, operating room, and in other patient populations. If correlations cannot be made, then the value of the information gleaned at the laboratory bench may not have significance for the patient. The primary divergence in this correlative approach can be in the

Peripheral quantitative computerized tomography confirmation of effect. In basic research, once a modality's result is *surmised* by electronic imaging, it is generates three-dimensional measurements of volumetric optimal to *confirm* the imaging data via postmortem bone density in the same manner as a clinical CT scanner. histology. Clinicians must have far more faith in electronic The three-dimensional data acquired facilitate the imaging and serum testing because in the clinical arena, calculation of bone volume by combining data from serial postmortem histologic analysis would not be an images down to 0.11 mm in thickness. Whereas the twoacceptable option. Once the clinician is satisfied that a dimensional instruments can provide information about the presence or absence and density of bone healing postbone infection is eradicated based on results from serology, x-ray, CT, or MRI, therapeutic intervention can trauma, the pQCT provides differential volume of cortical potentially be ceased. But in a laboratory evaluation of vs trabecular bone either in vivo or ex vivo. Due to its the efficacy of a new infection eradication regimen, enhanced sensitivity, drug efficacy can be evaluated at investigation by x-ray, CT, and MRI should be backed up earlier timepoints. This concept is becoming increasingly by histological assessment of the tissues to ensure that important as in vivo studies of experimental treatments there are no harbors of bacterial sequestrum present, or are demanding shorter experimental turnaround and that there is no incidental cellular modification as a result improved resolution. of the regimen. In the orthopaedic clinic, a DEXA scan Micro CT is a closed system unit similar in appearance to can interpret relative bone density in the osteoporotic a closed system x-ray unit except that this instrument patient. In the basic study of osteoporosis prevention, the produces volumetric CT data from serial images down to DEXA and CT scans can reveal which treatments 10 microns in thickness.⁸ At this level of resolution, promote superior bone density and quality.¹ But no quantitative static histomorphometric indices yielding imaging modality can provide the cellular ratios of precise estimates of strength are possible. This is valuable osteoclasts vs osteoblasts, the rates of lamellar bone to the orthopaedics researcher because these quantitative formation, or information on osteoblast and osteocyte indices are achieved without processing or staining of apoptosis. For this, techniques such as a histologic workup MMA sections. The nondestructive micro CT comprising undecalcified slides stained with methyl methodology for the determination of strength translates methacrylate (MMA) trichrome and von Kossa, as well as to no more "bone breaking" on the MTS 858 Bionix unstained slides for dynamic tetracycline labeling materials test system (MTS Systems Corp., Eden Prairie, analysis, are required. MN). With this technology, a rat tibia in an osteogenesis **Electronic Imaging Tools** study can be evaluated for strength and then submitted for A cabinet-style, closed system, variable kilovolt x-ray histological evaluation with all the cellular architecture unit is a two-dimensional x-ray tool that provides, by preserved, which means that significantly fewer animals today's standards, low resolution images of the relative will be needed throughout the course of the study.

density of the material within the specimen by using long Figure 1 shows a radiograph (x-ray) demonstrating

exposure times to yield images of differing contrast. bone loss due to breast cancer metastasis (MDA-MET) DEXA is a two-dimensional x-ray-based method for in a murine model. Although the presence of bone measuring bone density. What sets DEXA apart from resorption is evident by x-ray, visualization of the plain film x-rays is that DEXA technology can be used mechanism by which this occurs calls for a tartrate to quantitatively estimate the actual mineral content of resistant acid phosphatase (TRAP) stain performed on tissues, thus providing a more accurate determination of decalcified paraffin sections. As shown at 40X, bone density in vivo. For comparative purposes, osteoclasts are recruited and activated by the tumor longitudinal repeat measures of bone density are and are responsible for the bone destruction observed possible.7 on x-ray.9

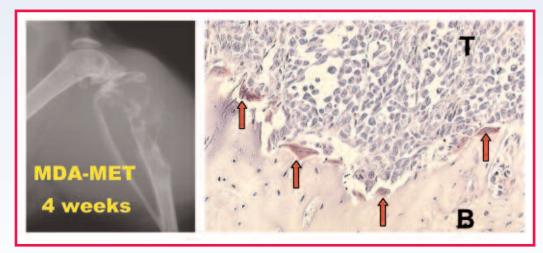

Fig. 1. T=tumor; B=bone.

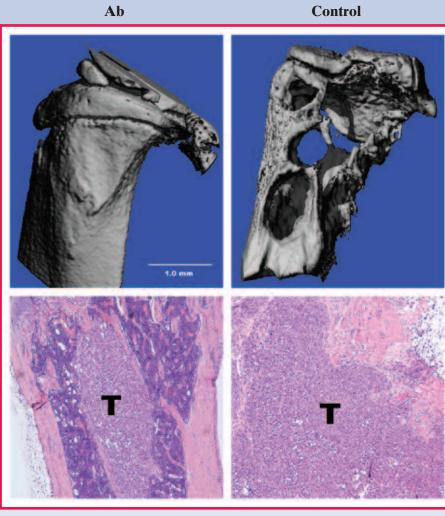

Fig. 2.

Control

ТХ

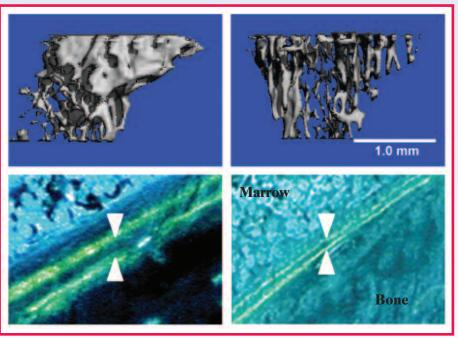

Fig. 3.

Figure 2 shows micro CT renderings of the tibiae of mice injected with tumor and treated with an experimental antibody treatment (Ab) or a control antibody (Control). While the micro CT image associated with Ab treatment shows maintenance of bone, the image of Control shows extensive bone destruction. However, the postmortem H&E straining of decalcified paraffin sections (Ab, 400X; Control, 100X) shows the presence of tumor (T) in both specimens that was not visualized by micro CT.

Figure 3 depicts micro CT renderings comparing bone micro architecture of a control mouse (Control) vs a mouse subjected to an experimental drug therapy (TX). While the images clearly depict a loss of bone as a result of the therapy, postmortem histologic analysis of a double-labeled single fluorochrome from undecalcified, MMA-embedded unstained sections indicates the mechanism of the bone loss; the primary reason for the lack of bone depicted by micro CT was not bone resorption as suspected, but rather suppression of normal bone formation¹⁰ (arrows) (Control, 100X; TX, 40X).

Figure 4 shows TRAP-stained osteoclasts seen in an undecalcified MMA section of bone (400X). Specific labeling locates osteoclasts (arrow) in situ, and their location relative to the cortical bone interface helps assess activity associated with bone resorption analysis.

Figure 5 shows specific immunohistochemical staining for a human chondrocyte-specific protein in a decalcified, paraffin-embedded section of human bone (arrows) (100X). Proper fixation and precise endpoint decalcification allow for a wide range of IHC procedures.

Figure 6 shows tetracycline double labeling as viewed in an unstained section of undecalcified MMAembedded murine bone (200X). Tetracycline is absorbed by newly forming bone at the time of administration. Two pulses of tetracycline at the appropriate times can assist in the evaluation of rates of mineral apposition and bone formation, calculated from the distance between the two labels (arrows).

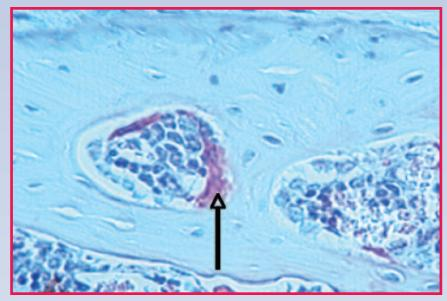

Fig. 4.

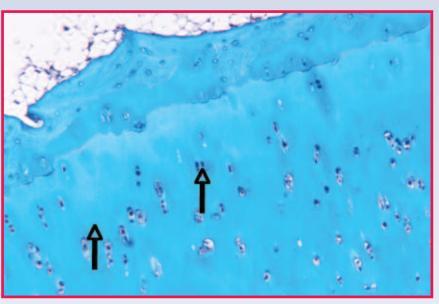

Fig. 5.

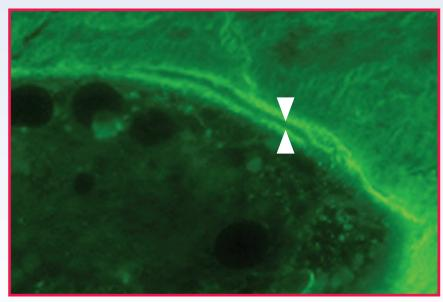

Discussion

So does this constantly evolving electronic imaging technology spell the end of histology in orthopaedic research? Not if there is a need for static and dynamic histomorphometric indices, double fluorochrome labeling, or bone cell histology. These techniques require a great deal of expertise and familiarity with a wide range of methodologies. For example, small samples derived from cartilage explants are processed through glycol methacrylate and sectioned and stained appropriately. Undecalcified samples containing metallic implants are embedded in specialized resins and submitted for "cut & grind" histologic preparation.¹¹ Throughout the myriad of studies in the orthopaedic research lab, precise decalcification, along with specific processing protocols and refinements in reagents and antibodies allow for application of antibodies such as VEGF (vascular endothelial growth factor), VEGF R1 and R2 (receptor 1 and 2), collagen types I, II, and III, BMPs (bone morphogenic proteins), and others. Apoptosis studies using TUNEL (terminal deoxynucleotidyl transferase biotin-d UTP nick end labeling) or caspase 3 staining are routinely performed in plastic, as well as studies involving RT-PCR and in situ techniques.¹²

There are numerous examples of the power of combinatorial experimental approaches that help to elucidate complex biological questions. We have used computed tomography to measure osteolysis around total hip replacement implants and its progression. Strong associations exist between the volume and progression of osteolysis and the polyethylene (PE) wear that occurs after implantation, suggesting that PE particles may be involved in bone loss. Tissue sampled from zones of osteolysis during implant revision surgery showed abundant PE particles, often within giant multinucleated cells. Immunohistochemistry and in situ hybridization demonstrated that cytokines that activate osteoclasts, such as receptor activator of NF-kappa B (RANK), RANK-ligand (RANKL), and tumor necrosis factor alpha (TNF α), were strongly expressed by large multinucleated cells containing PE debris.¹³ A strong correlation was found between the following four parameters: volume of bone loss, PE particles, RANK

expression, and TNF α expression. Importantly, correlative in vitro studies revealed that RANKL and TNF α synergize to increase the volume of bone resorbed. This suggests that the interaction of TNF α and RANKL promotes osteoclast activity associated with polyethylene wear.¹³ These (and other) data suggest that therapies targeting TNF activity may be useful in treating peri-implant osteolysis.¹⁴

Another example of a combinatorial approach is in experiments designed to elucidate the etiology of osteoarthritis. While this disease results in the destruction of articular cartilage, the subchondral cancellous bone also shows characteristic histological and histomorphometric changes. Using state-of-the-art molecular technologies, we have investigated the expression of skeletally active genes in OA.¹⁵⁻¹⁷ Significantly, some of the changes in gene expression can be directly related to structural changes, suggesting important genetic regulation of the bone changes seen in OA. We are currently using a combination of genomic and proteomic approaches to further investigate the basis of this disease. These modern approaches directly relate to the tissue level changes, and have led to the development of a field that we have termed molecular histomorphometry. All histomorphometric indices are measured including osteoid, trabecular bone area, volume, forming and resorbing surface, and cell numbers. Several of these histomorphometric indices can also be determined using micro CT and appear to correlate well with direct histological measures. However, dynamic histomorphometric measurements are only possible from unstained fluorescent labeled plastic sections. Conventional histomorphometric data remain the gold standard for the assessment of the cellular mechanisms of bone turnover. It is the marriage of the two techniques that provides the complete picture of bone turnover.

The Future of Orthopaedic Research

This blend of new technology with established histologic procedures has produced a highly desirable situation for the basic research community. And there is a great deal more to be learned from the careful application of these approaches. For example, very few transgenic animals produced around the world have been examined with respect to their skeleton. If they have, it usually involves only a cursory glance at the gross anatomy. Another example is the study of metastatic cancer in bone and why it is so difficult to treat. It requires a much better understanding at the tissue and cell level regarding the establishment, proliferation, and osteolytic behavior of cancer cells in bone. The vision of developing these systems to the point where they are more, rather than less, involved in skeletal research, as well as an integral part of the clinical diagnostic repertoire, must be pursued. In some institutions where basic sciencederived histology is a staple, the addition of new technology has actually increased histologic workload. The investigation of bone and musculoskeletal

pathology, whether using animal models or in vitro approaches, combined with powerful imaging and molecular tools, must eventually be related to diseases of the human musculoskeletal system. Results from the potent experimental armamentarium we have at our disposal are beginning to answer questions about what *does* happen rather than what *may* happen. Many recent grant submissions involving the new technologies described here have ultimately hinged on the correlation of histologic data with the imaging data acquired. If this trend continues, with the introduction of new equipment and the development of new technologies, the role of the histotechnologist will be necessary and remain prominent.

Acknowledgments

The authors wish to thank Dr. Dana Gaddy and Frances Swain for their technical support and critical review of this article.

Visit the Center For Orthopaedic Research at www.cor.uams.edu.

References

1. Suva LJ, Gaddy D, Perrien DS, Thomas RL, Findlay DM, Regulation of bone mass by nechanical loading: microarchitecture and genetics. Curr Osteoporos Rep. 2005;3:46-51.
 Stewart CL, Skinner RA, Hollis JM. Plexiglas-modified spur low viscosity embedding medium composite mold system for study of the effect of micro-motion on bone in growth. J Histotechnol. 1993;16:145-149.

3. Smeltzer MS Thomas IR Hickmon SG et al Characterization of a rabbit model of staphylococcal osteomyelitis. J Orthop Res. 1997;15:414-421.

4. Aronson J, Shen XC, Skinner RA, Hogue WR, Badger TM, Lumpkin CK Jr. Rat model of distraction osteogenesis. J Orthop Res. 1997;15:221-226.

5. Aronson J. Liu L. Liu Z. et al. Decreased endosteal membranous bone formation accompanies aging in a mouse model of distraction osteogenesis. J Regenerative Med [serial online], 2002;2:7-16.

6. Nelson CL, McLaren SG, Skinner RA, Smeltzer MS, Thomas JR, Olsen KM. The treatment of experimental osteomyelitis by surgical debridement and the implantation of calcium sulfate tobramycin pellets. J Orthop Res. 2002;20:643-647.

7. Fluckey JD, Dupont-Versteegden EE, Montague DC, et al. A rat resistance exercise regimen attenuates losses of musculoskeletal mass during hindlimb suspension. Acta Physiol Scand, 2002;176:293-300.

8. Bennett CN, Longo KA, Wright WS, et al. Regulation of osteoblastogenesis and bone mass by Wnt10b. Proc Natl Acad Sci U S A. 2005;102(9):3324-3329.

9. Bendre MS, Gaddy-Kurten D, Mon-Foote T, et al. Expression of interleukin 8 and not parathyroid hormone-related protein by human breast cancer cells correlates with bone metastasis in vivo. Cancer Res. 2002;62:5571-5579.

10. Rzonca SO, Suva LJ, Gaddy D, Montague DC, Lecka-Czernik B. Bone is a target for the anti-diabetic compound rosiglitazone. Endocrinology. 2003:145(1):401-406.

11. Skinner RA, Nicholas RW, Stewart CL, Vireday C, Processing of resected allograft bone containing an expanded polytetrafluorethylene implanted prosthetic ligament: comparison of paraffin, glycol methacrylate and Exakt grinding system. J Histotechnol. 1993:16:129-137

12. Hopwood B, Gronthos S, Kuliwaba JS, Robey PG, Findlay DM, Fazzalari NL. Identification of differently expressed genes between osteoarthritic and normal trabecular bone from the intertrochanteric region of the proximal femur using cDNA microarray analysis. Bone. 2005;36:635-644.

13. Havnes DR. Crotti TN. Potter AE, et al. The osteoclastogenic molecules RANKL and RANK are associated with periprosthetic osteolysis. J Bone Joint Surg Br. 2001;83:902-911. 14. Crotti TN, Smith MD, Findlay DM, et al. Factors regulating osteoclast formation in human tissues adjacent to peri-implant bone loss: expression of receptor activator NFkappaB, RANK ligand and osteoprotegerin. Biomaterials. 2004;25:565-573.

15. Kuliwaba IS Findlay DM Atkins GI Forwood MR Fazzalari NL Enhanced expression of osteocalcin mRNA in human osteoarthritic trabecular bone of the proximal femur is associated with decreased expression of interleukin-6 and interleukin-11 mRNA. J Bone Miner Res. 2000;15(2):332-341.

16. Fazzalari NL, Kuliwaba JS, Atkins GJ, Forwood MR, Findlay DM. The ratio of messenger RNA levels of receptor activator of nuclear factor kappaB ligand to osteoprotegerin correlates with bone remodeling indices in normal human cancellous bone but not in osteoarthritis. J Bone Miner Res. 2001;16:1015-1027.

17. Hopwood B, Gronthos S, Kuliwaba JS, Robey PG, Findlay DM, Fazzalari NL Identification of differentially expressed genes between osteoarthritic and normal trabecular bone from the intertrochanteric region of the proximal femur using cDNA microarray analysis. Bone. 2005;26:635-644.

Orthochromatic and Metachromatic Action of Toluidine Blue: Application in the Staining of Mohs Micrographic Frozen Sections for the Detection of Basal Cell Carcinoma

> Marie Tudisco, HT(ASCP) **Memorial Sloan Kettering Cancer Center** New York, NY tudiscom@mskcc.org

Abstract

Mohs micrographic surgery is a surgical technique 7. Clear in 2 changes of xylene substitute – designed to conserve normal tissue, which reduces 10 dips each patient disfigurement resulting from the surgical removal of skin cancers. This is accomplished by 8. Coverslip and mount with permanent compatible removing the tumor one layer at a time, after which the mounting medium surgeon verifies microscopically if more tumor is Water and alcohol are the two solvents used most often present, necessitating the removal of an additional to prepare dye solutions, each of which can remove layer. In some instances, a patient's tumor may be so dyes by means of physical action. The term advanced that removal of surgical layers may continue differentiation refers to the partial removal of dye, for a day or more before the surgeon is certain that all which provides specificity of staining for different of the tumor has been removed. tissue structures. Following differentiation, the slides The Mohs surgery laboratory is required to rapidly were cleared in a xylene substitute and mounted with a prepare stained frozen sections from each layer of tissue permanent mounting medium and coverglass.

submitted by the surgeon. This will allow the surgeon to examine the slides microscopically to determine if additional surgery is necessary. When a layer contains no tumor, the surgical margins are declared to be clear of tumor and no more surgery is required.

While some laboratories perform hematoxylin and or connective tissue, stained a metachromatic eosin (H&E) staining of frozen section slides, others pink/magenta color.² prefer to perform rapid metachromatic staining to We observed that toluidine blue is an effective and reduce the time it takes to get results back to the useful stain for Mohs surgery due to its unique surgeon. We examined the value of toluidine blue for property of staining basal cell carcinoma stroma the staining of Mohs frozen sections by demonstrating red/purple. Islands of basal cell carcinoma retain the its orthochromatic and metachromatic properties blue orthochromatic dye and the stroma is highlighted when applied to skin samples containing basal cell by the metachromatic reaction. carcinoma (BCC).

Materials and Methods

Thiazines are excellent specific nuclear stains extracted Tissue was surgically excised by the Mohs surgical by alcohol. Toluidine blue is a synthetic dye derived method. Fresh, unfixed skin tissue was embedded and from substances found in coal tar. Coal tar dyes are frozen in OCT[™] compound (Sakura Finetek, Torrance, typically soluble in both water and alcohol, but CA). Blocks were cut at 6 microns by frozen section toluidine blue has a greater solubility in water than method on a cryostat. Frozen sections were picked up alcohol. Toluidine blue is a basic dye with on coated slides and placed on a slide warmer for metachromatic properties. Generally, it is employed as 30 seconds to ensure good adhesion during the staining a nuclear stain and used regressively (overstained) and process and subsequently placed in 95% alcohol for extracted rapidly in alcohol. In routine histology, it is fixation. Residual embedding medium compound was used to stain amyloids and mast cells. Cell nuclei are removed in a luke warm tap water rinse. acid in character. DNA, the major chemical component of the nucleus, contains metabolically inactive heterochromatin and is stainable with basic dyes. In

Slides were stained regressively in filtered 1% aqueous toluidine blue as follows¹:

- 1. Fix slides in 95% alcohol 1 minute
- 2. Rinse in warm tap water several changes
- 3. Immerse in filtered 1% aqueous toluidine blue -2 minutes
 - 4. Rinse in tap water 30 seconds
 - 5. Rapidly differentiate in 2 changes of 95% alcohol using gentle agitation to partially decolorize (remove) excess stain
 - 6. Dehydrate in 3 changes of 100% alcohol -5 dips each

Results

Microscopic examination revealed both micronodular and infiltrative BCC. Tissue components, nuclei, and islands of basal cell carcinoma retained the original orthochromatic blue color. The surrounding stroma,

Discussion

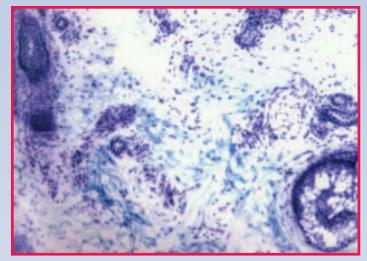

Fig. 1. Basal cell tissue components and nuclei stain orthochromatic blue. 100X

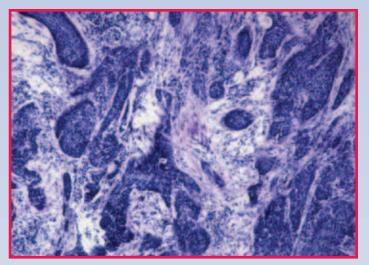

Fig. 2. Orthochromatic and metachromatic properties of toluidine blue demonstrating dense blue staining of BCC with pink highlighted stroma. 100X

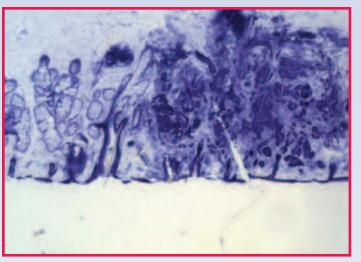

Fig. 3. Micronodular BCC with highlighted stroma. 20X

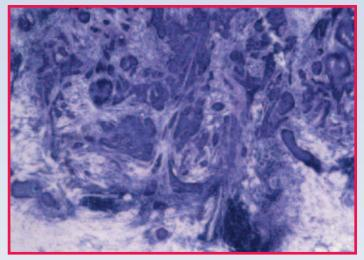

Fig. 4. Micronodular BCC with highlighted stroma. 100X

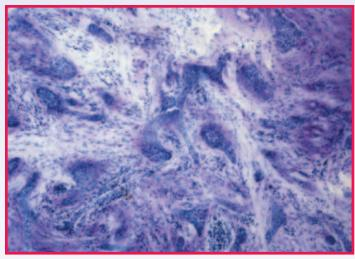

Fig. 5. Infiltrative BCC with pink stroma surrounding islands of blue BCC. 40X

malignancy, the nucleus undergoes changes, including increased size and irregular shape, hyperchromatic staining pattern, and an enlarged nucleolus.² Staining results associated with malignant cells are: cytoplasm and nissl substances—light blue; nuclei—deep purple; mast cells-red to deep violet; erythrocytes-green to pale yellow.³

Metachromasia (beyond color) refers to a shift in the color of a dye due to dimerization or binding to biopolymers. Charged elements within tissue alter the absorbed wavelength of visible light, changing the hue of the bound dye. Hues range from magenta to dark blue. A single dye may react with tissue components and stain each a color that is different from the original orthochromatic color of the dye. This selectivity may account for chemical factors while another part may be absorbed for physical reasons, such as density and surface area of the absorbing medium. If a dye is bonded physically to the tissue components, it is easily differentiated. However, a dye is not so readily removed when there is a chemical bond between a

tissue and that dye. Metachromasia is thought to result from dense packing of the dye molecules to anionic sites on mucopolysaccharides. Basal cells produce mucinous stroma. Stroma, or connective tissue proper, may include fibroblasts, mast cells, histiocytes, adipose cells, reticular collagen and elastin, osteocytes, chondroblasts and chondrocytes, blood-thinning cells, and intracellular substances, eg, sulfated and nonsulfated mucopolysaccharides (carbohydrates).⁴ Sulfated mucopolysaccharides are the most active naturally occurring substances that will stain metachromatically. Acid mucopolysaccharides stain pink. Therefore, islands of basal cell carcinoma retain the blue orthochromatic dye and the surrounding stroma highlights in a red metachromatic hue.²

Toluidine blue is a synthetic coal tar dye that is blue in color and acts as a base (cation) in solution. It is **Molecular Structure of Toluidine Blue**^{5,6} commonly used regressively and is useful for staining Substances that stain metachromatically are sometimes nuclei as well as mast cell granules and nissl substances. called chromotropes and have a high molecular weight. In general, it exhibits pink metachromatic staining in The appearance of certain atomic groupings associated areas rich in anionic groupings in tissue (such as acid with benzene rings in a compound's structural formula mucosubstances), allowing the bound dye molecules to may be associated with color and are called interact with one another, forming dimers and polymers. chromophores.³ These include C = C; C = S; C = N; In skin lesions it will stain basal cell carcinoma C = O; $\hat{N} = N$; N = O, and NO_2 . The greater the number stroma a red/purple color, accentuating cytoplasmic of chromophore groups that appear in a compound's differentiation with hues different from that of the molecular formula, the more intense the color of that orthochromatic color of the dye. Toluidine blue is an substance. In addition, color intensity increases as the effective stain for Mohs frozen sections and is number of hydrogen atoms increases. As a rule, yellow successfully used by many Mohs laboratories. dyes are simpler in structure while red to violet and Acknowledgments blue to green dyes are more chemically complex.

(CH ₃) ₂ N	N + S CH ₃ NH ₂
Common name	Toluidine blue
Suggested name	Toluidine blue 0
C.I. Number	52040
C.I. Name	Basic blue 17
Dye Class	Thiazine
Ionization	Basic
Solubility in water	3.82%
Solubility in ethanol	0.57%
Absorption maximum	620-622 nm
Colour	Blue
Empirical formula	C ₁₅ H ₁₆ N ₃ SCI
Formula weight	305.84

Advantages of Toluidine Blue

- 1. Staining sequence requires fewer steps and less time.
- 2. Economical and space-saving.
- 3. The unique property of metachromasia imparts an identifiable staining pattern to basal cell carcinoma.

Disadvantages of Toluidine Blue

- 1. Lack of a counterstain for extracellular components.
- 2. The consistency of the stain is thick and requires coated slides and a slide warmer to prevent sections from floating off during the staining process.
- 3. A learning curve is expected to recognize unusual or difficult tumors.
- 4. Solution is not stable at a high pH of 10 and should be used fresh within a few hours of preparation.

Summary

Thank you to Kishwer Nehal, MD and Yogesh Patel, MS.

References

1. Norfleet D, ed. Special stains applicable to Mohs surgery. In: Mohs Surgery. St. Louis, Mo: C.V. Mosby; 1999:133.

2. Tran D, Golick M, Rabinowitz I, Rivkin D, Elgart C, Noridlow B. Hematoxylin and safranin O staining of frozen sections. Dermatol Surg. 2000;26(3):197-199. 3. Sheehan D, Hrapchak B. Theory and Practice of Histopathology. 2nd ed. St. Louis, Mo:

C.V. Mosby; 1980:125,140,180.

4. Young B. Basic Histopathology. 3rd ed. San Francisco, Calif: Churchill Livingstone; 1966.277

5. Lillie RD, ed. Conn's Biological Stains. 9th ed. Baltimore, Md: Williams & Wilkins; 1977.304

6. Budavari S, O'Neil MJ, Smith A, Heckelman PE, Kinneary JF, eds. The Merck Index. 12th ed. Norwell, Mass: Kluwer Academic Publishers/Chapman & Hall; 1996;1624.

Say good night to overnight processing.

The new Tissue-Tek[®] Xpress[®] Rapid Tissue Processor marks a new dawn in the practice of clinical pathology. For the first time in histology, same-day specimen diagnosis is possible.

- Continuous throughput of 120 specimens per hour delivers dramatic improvements in laboratory workflow
- Biopsy and routine specimens can be processed simultaneously, offering flexibility and eliminating batching
- Microwave technology accelerates processing and provides uniform distribution of energy for consistent high-quality results

- Novel system of four onboard reagents are packaged ready to use, and provide significant reagent volume savings
- Reagents contain no formalin or xylene, preserving DNA, RNA, and proteins in the paraffin block
- The Xpress[®] processing method is compatible with molecular pathology techniques



Rapid Tissue Processor



Sakura Finetek U.S.A., Inc. • 1750 West 214th Street Torrance, CA 90501 U.S.A. • Phone: (800) 725-8723



www.sakuraus.com



The Historical Evolution of **Hematoxylin and Basic Fuchsin Staining of Biological Samples**

Éowyn Corcràin **Histotechnology Student Medical University of South Carolina Charleston**, **SC** egane@musc.edu

Introduction

In 1502, only 10 years after Christopher Columbus Hematoxylin and basic fuchsin were two of the first reached San Salvador, the Spanish discovered the dyes to be used for histological staining. Although both secret of the logwood tree.¹ They brought it to Spain were originally used to color textile fibers, each made where it was an immediate success, favored over significant contributions to scientific progress after indigenous botanical and lichen dyes because of its their adoption as biological stains. Despite having been color-fastness and relative affordability. The popularity in use for so long, hematoxylin and basic fuchsin are of the dye spread throughout Europe, but met with still two of the most commonly used biological dyes in resistance in England where its use was outlawed due the world today.^{1,2} to claims of poor color quality. Apparently the Mayan The Need for Dyes in Tissue Science mordanting process had not survived the trip, but the Since the development of microscopy in the late 16th law was repealed almost 100 years later after English century, scientists have worked to improve the means dyers adopted this technique.^{4,5}

of visualizing microscopic structures. However, the Meanwhile, the shipping trade in logwood was booming. Spain, and later England, set up logwood plantations around South and Central America and the Caribbean. In the 17th century, just one transatlantic shipment of logwood could sell for more than a year's worth of any other shipped cargo.⁵ All this floating currency lured not only freelance pillagers, but also warring nations into the game of piracy.¹ For more than two centuries, logwood production dominated the Central-American colonies. Indian and African slave loggers, known as Baymen, moved tens of thousands of tons of logwood out of the Central-American and Caribbean swamps each year. By 1800, massive importation had flooded the European logwood market and hematoxylin became considerably less profitable.⁵ Within 50 years, economical, vivid synthetic dyes were introduced, but as hematoxylin was losing favor as a textile dye, it was finding a new home in science.

microscopic observation of biological specimens, especially the more transparent tissues and organisms, presented a few serious obstacles. It is difficult to see detail in many untreated specimens when using a light microscope and, even if detail can be made out, an observer may still have trouble discriminating different structures. In 1719, microscopist Anton van Leeuwenhoek made a significant step toward resolving these issues when he colored his muscle tissue specimens with extract from the spice saffron in an attempt to disclose the cellular structure of the tissue.³ According to his illustrations, this first attempt at tissue staining did not yield any substantial gain in visible tissue detail. However, the introduction of his idea-staining tissues with dye in order to enhance detail and distinguish discrete structures-set the stage for future work by other scientists. Only through the subsequent development and optimization of dyes and histological staining In the 1830s and 1840s, scientists began experimenting techniques did it become possible to reveal and study with hematoxylin in staining tissue sections. In 1865, the minute structure of tissues.

Franz Böhmer made a significant breakthrough when Long before scientists began experimenting with he combined a mordant with his hematoxylin after tissue staining techniques, vast industries had already studying the fabric dyeing process. Later, researchers been developed around the science of staining textile developed many different methods of staining with fibers with a variety of natural dyes. Many of these hematoxylin-modifying color and character of the dyes, including hematoxylin, were part of ancient or stain by varying mordants and oxidation protocol.⁶ even prehistoric fiber processing methods that were Today, hematoxylin remains the most commonly used imported to Europe as western nations built up their histological dye and it is the foundation of many tissue colonial empires.⁴ It was with this array of mostly stains.1 plant-derived colorants that histologists initially worked to illuminate the detail in cellular structures.³

Hematoxylin: Natural Dye With Staying Power

The history of hematoxylin staining dates back to its use in the pre-Columbian civilizations of Central America.¹ The Mayans and Aztecs used the dye extensively in the coloration of cotton and animal fiber. Hematoxylin is derived from the heartwood of the logwood tree, *Haematoxylin campechianum*. To use the dye, the Mayans boiled the heartwood in water to extract the hematoxylin and then let the solution oxidize with exposure to air. Tannins from the wood supplied iron, which acted as a mordant and allowed the dye to impart a rich, permanent black color.⁵

Basic Fuchsin

The advent of synthetic dyes in the mid-1800s, spawned by Perkins' accidental discovery of the dye mauve,⁷ drastically changed the textile industry and facilitated the development of novel histological staining techniques that would not have been possible using the previously available natural dyes.^{3,8} In 1856, Natanson synthesized the magenta-colored dye basic fuchsin, also called rosaniline. The textile industry already produced satisfactory red colors using cochineal and madder dye, but the introduction of the synthetic fuchsin was important because it spawned the development of many synthetic rosaniline variants within a few years.³

This flood of new synthetic dyes was a boon for the variety-craving textile industry, but it also offered potential to histologists. In 1863, Waldever used a basic fuchsin variant in combination with blue and purple synthetic dyes and found that fuchsin would stain cytoplasm and nuclei differently. Basic fuchsin became important in organic chemistry with Schiff's formulation of the Schiff's reagent in 1866. This stain made it possible to detect aldehyde and carbonyl functional groups in solutions and in tissues. Böttcher pioneered alcohol differentiation following fuchsin staining in 1869, and Feulgen later extended Schiff's work by using Schiff's reagent to disclose DNA.2,3

Despite the serious public health scourges of the day, it is somewhat surprising that the use of dyes for staining biological specimens occurred first in tissues. Bacteria staining lagged behind histological applications, due in part to the late realization that these minute, microscopic entities were in fact involved in disease. The late 1800s saw the advent of techniques to stain the tubercle bacillus, the causative agent of tuberculosis, which even predated the work of Gram (1884).

From the early work of Paul Erhlich later modified by Franz Ziehl (1882) and even later by Frederick Neelsen (1883), basic fuchsin achieved acclaim as an essential dye for acid-fast staining. Today, the Ziehl-Neelsen stain remains largely unchanged from the original method. utilizing a solution of basic fuchsin with phenol (carbol fuchsin) to stain the organism's wall. This method is a wellknown and important staple in the clinical laboratory's armamentarium for identifying infectious disease.

In contrast, today's Gram stain bears little resemblance to Gram's initial technique as he never utilized a counterstain and he didn't appreciate the significance that some bacteria did not stain with his method.³ Today, we classify bacteria as Gram positive or Gram negative based upon an organism's ability to retain the dye crystal violet. This observation reflects differences in cell wall composition, which has implications for susceptibility to the different classes of antibiotics. Modern Gram staining techniques utilize basic fuchsin (or safranin) as a commonly used counterstain for Gram negative organisms.

The widespread use of basic fuchsin for the staining of carbohydrates, nucleic acids, and microorganisms makes it one of the most commonly used dyes in the histology laboratory today.

References

1. Titford M. The long history of hematoxylin. Biotechnic Histochem. 2005;80(2):73-78. 2. Puchtler H, Meloan SN, Brewton BR. On the history of basic fuchsin and aldehyde Schiff reactions from 1862 to 1935. Histochemistry. 1975;41(3):185-194.

3. Clark G, Kasten FH. History of Staining. 3rd ed. Baltimore, Md: Waverly Press 1983:35-43, 77-86, 206-208

4. Adrosko RJ. Natural Dyes and Home Dying. Mineola, NY: Dover Publications Inc; 1971:3-12, 45-47.

5. Armstrong WP. Logwood: the tree that spawned a nation. Pacific Horticulture 1992;53(1):38-43.

6. Allison RT. Haematoxylin-from the wood. J Clin Pathol. 1999;52:527-528. 7. Liles JN. The Art and Craft of Natural Dyeing. Knoxville, Tenn: University of Tennessee Press; 1990:2-3.

8. Garfield S. Mauve: How One Man Invented a Color That Changed the World. London, England: W. W. Norton & Co: 2001:3-60.

Sometimes Once Is Not Enough

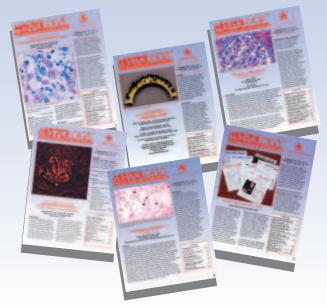

That's why Sakura features the *HistoLogic*[®] Archives on its web site at www.sakuraus.com. Whether you want to review recent advances or decades-old innovations in histology, you can find ample material in our archives.

The *HistoLogic*[®] Archives enables users to access articles from past *HistoLogic*[®] issues dating back to 1971. Just type in a keyword in our archive search engine or look up an article by subject category. It's that simple.

The *HistoLogic*[®] Archives. Another resource that demonstrates Sakura dedication to histology.



The Only Cal/EPA Certified Formalin Waste Treatment Technology

Tissue-Tek[®] Neutralex[®] Formalin Neutralizer is the ONLY hazardous waste treatment technology certified by the California EPA for safe drain disposal of formalin waste.

What does the certification mean to California and other states?

Cal/EPA has independently tested and evaluated the Neutralex[®] treatment technology and it certifies that all formalin waste treated with Neutralex[®] will not pose any hazard to public health and safety or to the environment. It is the only product on the market today to carry the approval seal from Cal/EPA.

In addition to Tissue-Tek[®] Neutralex[®] Formalin Neutralizer, there are three unique companion products available to help absorb and neutralize formalin waste.

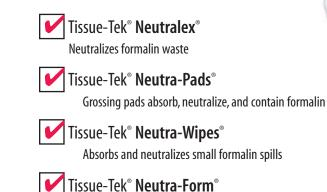

Contains and neutralizes large formalin spills

Each is designed to deliver safe, efficient, and economical results for the treatment of formalin waste.

With this extraordinary system, you will have all the confidence your lab needs to meet all federal, state, and local ordinances.

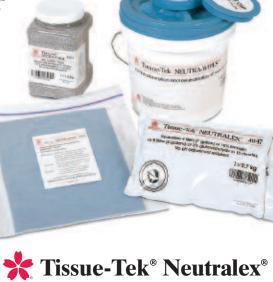

Formalin Neutralizer



www.sakuraus.com

Personals

st day mutual osphere as more omething ed to that, is yours.

ard-winning ke you smile our happiness et in the way d on to values prought on by a is necessary.

forget the goals stay hard-working ystem that special he to share without id last a lifetime. that whatever

ise d will happen.

Innovative tissue processor seeks PPL (Progressive Xpress Yourself! Pathology Lab) for long-term relationship. Looking for daytime companionship only; no overnights. If you like to live in the fast hane but enjoy the consistency and reliability of a true partner, look no further. Visit my web site at www.tissuetekxpress.com to read more about me ... you won't be disappointed.

High-throughput stainer seeks compatible coverslipper Let's Get Together for enduring relationship. Let me show you a new dimension of flexibility in your lab., my only desire is to complete your life with quality that's clear to see, slide after slide. Learn more about my charms at

www.prismafilm.com.

Melt Your Troubles Away With Me Hard-working embedding system yearns to find that special someone to share a life free of stress and manual labor. I'll be attentive to all your embedding needs, large and small. Write me at mail@corp.sakuraus.com... I promise to respond to all inquiries!

Now meet your match in the lab with the Tissue-Tek[®] Prisma[™] Automated Slide Stainer and the Tissue-Tek[®] Film[™] Automated Coverslipper. These partners in productivity work together to make slide staining and coverslipping a true marriage of convenience.

- Fully integrated system provides complete walkaway convenience
- Unique platform combines three separate work stations for routine staining, special stains, and coverslipping
- System enables continuous loading of up to 60 slides at a time—up to 500 slides per hour

Discover love at first slide.

' Tissue-Tek® Prisma™/ Film™

Automated Slide Stainer and Coverslipper

- Flexible Prisma[™] reagent reservoir configurations permit simultaneous runs of H&E and special stain protocols
- Color touch-sensitive Prisma[™] menu screens offer intuitive programming and instant visual tracking of staining runs
- Tissue-Tek[®] Prisma[™] is compatible with histology and cytology protocols
- System instruments may be operated independently



Trusted Innovation[®]

Facts About Alcohol Dehydration of Tissue Samples

Gustave Mondragon, HTL (ASCP) Histology Laboratory Manager Greensboro, NC

gmondragon@gsopath.com

The dehydration of tissue samples in a processing cycle is defined as the gradual removal of water from interstitial spaces in the specimen; this is normally accomplished by a hydrophilic dehydrant such as alcohol. Before molten paraffin can be infiltrated in the tissue, water must be completely removed. Ethyl alcohol (ethanol) is the most commonly used dehydrant in tissue processing. Tissues are immersed in increasing concentrations of ethanol diluted in water, such as 50%, 95%, and 100% solutions. Ethanol is commercially supplied as absolute alcohol rectified to 96% or 98%; for practical purpose it is considered to be 100% alcohol.

The hydrophilic capabilities of a downgraded mixture of alcohol result in a slow and steady displacement of interstitial water preventing what is known as osmotic shock. Osmotic shock is the abrupt disruption of delicate tissue structures by the rush of poorly diluted alcohol into the sample. Integral tissue components such as connective tissue fibers and cellular components become distended or damaged by the effects of dehydration. In addition to the hydrophilic effect of alcohol in tissue dehydration, interstitial dehydration takes place by the physical mechanism of exchanged diffusion. Exchanged diffusion occurs when the concentration of water in one region is greater than in another. In our dehydration model, the higher concentration of water is found in the graded alcohol surrounding the tissue where the lower concentration of water is found.

There is another type of dehydration that is more harmful to tissue samples than the extirpation of interstitial water; it is the removal of structural bound water. Bound water molecules are normally attached to proteins by hydrogen bonds (hydrogen bonding occurs when covalently bonded hydrogen is attracted to atoms that have a strong electronegative charge) and are part of the structural configuration of the amino acids. Bound water is removed by alcohol during excessive dehydration and harsh and irreversible changes of tissue morphology result. Tissue samples become chalky white, dried, and unmanageable during microtomy. The collagenous portion of the tissue section acquires a glassy multidimensional appearance that is difficult to focus on under the high power of a light microscope.

In sum, the efficiency of dehydrating agents such as ethyl alcohol and isopropanol is directly proportional to their water binding capacity. These powerful hydrogen binding dehydrants compete with tissue molecules for the availability of water molecules, a contest usually credited to alcohol because of its efficiency in removing interstitial and bound water.

Sakura Finetek U.S.A., Inc. • 1750 West 214th Street Torrance, CA 90501 U.S.A. • Phone: (800) 725-8723

©2005 Sakura Finetek U.S.A., Inc.

www.sakuraus.com

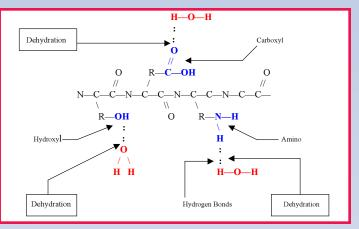

Bound water is integral in the steric interaction of the protein molecule. Water molecules are found attached to carboxyl (COOH), hydroxyl (OH), and amino (NH₂) groups in amino acids. Hydrogen bonds, denoted by ":" in the figure above, link water molecules to these three groups and are broken by excessive alcohol dehydration. These irreversible changes result in brittleness and alteration of the refractive index of the tissue, an artifact that can be seen microscopically as a glassy and multidimensional connective tissue.

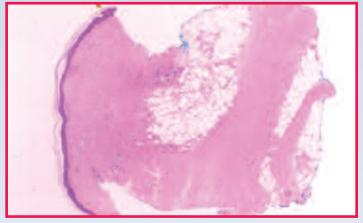

Fig. 1. Photomicrograph of a skin excisional biopsy. The dermal collagen, compacted and intact, is indicative of adequate dehydration during processing. The absence of over-dehydration artifact facilitates the pattern of analysis of the skin disorder. H & E stain, 20X

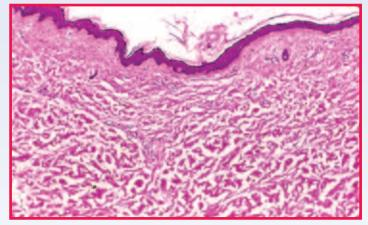

Fig. 2. Skin sample showing severely distended collagen in the dermal portion of the specimen due to excessive dehydration during processing. Notice the collagen bundles are coarse and glassy in appearance, difficult to focus under a light microscope; this artifact is the result of alterations in the refractive index of the tissue section. H&E, 100X

References

- 1. Carson FL. Histotechnology: A Self Instructional Text. 2nd ed. Chicago, Ill: ASCP Press; 1997.83
- 2. Sheehan D, Hrapchak B. Theory and Practice of Histopathology. 2nd ed. St. Louis, Mo: C.V. Mosby; 1980:125, 140, 180.
- 3. Graham Solomons TW, Fryhle CB. Organic Chemistry. 8th ed. Hoboken, NJ: John Wiley & Sons, Inc; 2004.
- 4. McManus JFA, Mowry RW. Staining Methods Histologic and Histochemical. New York NY: Harper & Row; 1960.

	Mark Yo	ur Calen	dar!
	Educational Opp	ortunitie	es in 2006
June 15 June 16	NSH Teleconference 1:00 pm Eastern Time Contact: (301) 262-6221 histo@nsh.org Title: "Dilutions, Ratios, Percentages. Titres and Their Mathematics" Contact: Jerome Jasso University of Texas Health Sciences Ctr/ San Antonio	September 9-14	NATIONAL SOCIETY FOR HISTOTECHNOLOGY SYMPOSIUM/CONVENTION Site: Phoenix, AZ Contact: Aubrey Wanner, NSH Office Tel: (301) 262-6221 Fax: (301) 262-9188 Env: (301) 262-9188
	Teleconference 12:00 pm Central Time (800) 982-8868 Title: "How To Prepare For The IHC Qualification Exam" Speaker: Ethel Macrea, HT(ASCP), Q-IHC Ventana Medical Systems Inc. Tucson, AZ	September 15	Email: Aubrey@nsh.org University of Texas Health Sciences Ctr/ San Antonio Teleconference 12:00 pm Central Time (800) 982-8868 Title: "Issues in Processing Breast Specimens" Contact: I-Tien Yeh, MD University of Texas Health Science Center
June 17	New Mexico Society for HistotechnologySite:Albuquerque, NMContact:Sally BreedenEmail:sbreeden@nmda.nmsu.edu	October 20	San Antonio, TX University of Texas Health Sciences Ctr/ San Antonio Teleconference 12:00 pm Central Time (800) 982-8868
July 19	NSH Teleconference 1:00 pm Eastern Time Contact: (301) 262-6221 histo@nsh.org Title: "Troubleshooting Silver Stains" Speaker: Joan Vesey HT(ASCP)		Title: "Troubleshooting Special Stains Techniques" Speaker: Jerry Santiago, BS, HTL(ASCP)QIHC Florida Community College Jacksonville, FL
	Richard-Allan Scientific Kalamazoo, MI	November 15	NSH Teleconference 1:00 pm Eastern Time Contact: (301) 262-6221 histo@nsh.org Title: "The Science of Tissue Processing"
July 21	University of Texas Health Sciences Ctr/ San Antonio Teleconference 12:00 pm Central Time (800) 982-8868 Title: "Identification of Common Pathogenic Fungi and Parasites in Histologic Sections"		Title:"The Science of Tissue Processing"Speaker:Sherri L. Anderson, HTL(ASCP)Thermo Electron CorporationPittsburgh, PA
	Speaker: Elizabeth A. Sheppard, MBA, HT(ASCP) Ventana Medical Systems, Inc. Tucson, AZ	November 17	University of Texas Health Sciences Ctr/ San Antonio Teleconference 12:00 pm Central Time (800) 982-8868 Title: "Reduction of Medical Errors:
August 18	University of Texas Health Sciences Ctr/ San Antonio Teleconference 12:00 pm Central Time (800) 982-8868 Title: "Regulatory Issues for the Non-Clinical Histology Laboratory" Speaker: Diane L. Sterchi, MS HT/HTL (ASCP), EM (MSA)		Applications for the Histology Laboratory" Speaker: Terri Braud, HT(ASCP) University of Virginia Medical Center Charlottesville, VA

To receive your own copy of *HistoLogic*,[®] or to have someone added to the mailing list, submit home address to: Sakura Finetek U.S.A., Inc., 1750 West 214th Street, Torrance, CA 90501. The editor wishes to solicit information, questions, and articles relating to histotechnology. Submit these to: Vinnie Della Speranza, *HistoLogic*[®] Editor, 165 Ashley Avenue, Suite 309, Charleston, SC 29425. Articles, photographs, etc, will not be returned unless requested in writing when they are submitted.



Sakura Finetek U.S.A., Inc. 1750 West 214th Street Torrance, CA 90501

Presorted Standard **US Postage** Paid EPI Fulfillment 49018

